AUCTORES

Globalize your Research

**Research Article** 

# A Modified Angled Plate for Fixation of Proximal Femoral Varus Osteotomy in Paralytic Hip Dislocation

#### Ibrahim Elsayed Abuomira<sup>1</sup>, Barakat El-Alfy<sup>2\*</sup>, Mahmoud Seddik<sup>3</sup>, Khamis Mohammed Ahmed<sup>4</sup>, Sayed Khashaba<sup>5</sup>, and Amer Al-kot<sup>5</sup>

<sup>1</sup>Assistant professor of Orthopedics and Traumatology, Faculty of Medicine, Al-Azhar University, Egypt.

<sup>2</sup> Professor of Orthopedics and Traumatology, Faculty of Medicine, Mansoura University, Egypt.

<sup>3</sup> Professor of Orthopedics and Traumatology, Faculty of Medicine, Al-Azhar University, Egypt.

<sup>4</sup> Assistant lecturer of Orthopedics and Traumatology, Faculty of Medicine- Al-Azhar University, Egypt.

<sup>5</sup> Lecturer of Orthopedics and Traumatology, Faculty of Medicine- Al-Azhar University, Egypt.

\*Corresponding Author: Barakat El-Alfy, Professor of Orthopedics and Traumatology, Faculty of Medicine, Mansoura University, Egypt

## Received Date: September 29, 2022; Accepted Date: December 26, 2022; Published Date: January 07, 2023

**Citation:** Ibrahim E. Abuomira, Barakat El-Alfy, Mahmoud Seddik, Khamis M. Ahmed, Sayed Khashaba, et al, (2023), A Modified Angled Plate for Fixation of Proximal Femoral Varus Osteotomy in Paralytic Hip Dislocation, *J. Clinical Orthopedics and Trauma Care*, 5(1); **DOI**:10.31579/2694-0248/050

**Copyright:** © 2023, Barakat El-Alfy. This is an open access article distributed under the Creative Commons Attribution License, which permits unrestricted use, distribution, and reproduction in any medium, provided the original work is properly cited.

## Abstract

**Objectives:** Femoral osteotomy is an important step in the management of paralytic hip dysplasia. Fixation by the angled plate is demanding and carries the risk of many complications. In this study, we made certain modifications for the angled plate, and we aim to assess the results of the modified plate for fixation of proximal femoral varus osteotomy in paralytic hip dysplasia.

**Method:** Twenty patients with paralytic hip dislocation were included in this study. The ages ranged from 5 to 15 years with an average of 9 years. There were 12 boys and 8 girls. Seventeen patients had cerebral palsy and 3 had meningocele disease. Pre-operative radiographs were done, and the migration percentage (MP), acetabular index (AI), and neck-shaft angle (NSA) were measured. All patients were treated by open reduction, pelvic osteotomy, and proximal femoral varus osteotomy. The femoral osteotomy was fixed by the modified angled plate in all cases.

**Results:** The osteotomy sites united in all patients and the average time of union was 3 months. The acetabular index, migration percentage, and neck-shaft angle were reduced postoperatively. This reduction was statistically significant. The hips remained stable throughout the period of follow-up in all patients. No cases were complicated by nonunion or implant failure.

#### **Conclusion:**

The modified angled plate (canulated interlocking blade plate 90°) is a good method for the fixation of proximal femoral varus osteotomy in the management of paralytic hip dislocation. The modifications have made it easier for application and stable for fixation.

**Keywords:** proximal femoral osteotomy; cannulated interlocking blade plate; modified angled blade plate; paralytic hip dysplasia

# Introduction

Hip affection in children with cerebral palsy (CP), Myelomeningocele, and other neuromuscular disorders range from the hip at risk to frank dislocation with significant affection for the patient quality of life [1-3].

Early surgical management of paralytic hip dislocation brings benefits to patients, by reducing their pain, improving their sitting position, and facilitating their hygienic measures. The goal of surgical treatment is to ensure that the femoral head is located perfectly in its anatomical position, without risk of dislocation. This is usually done by soft tissue release, open reduction, and proximal femoral varus osteotomy with or without pelvic osteotomy [4-6]. The pelvic osteotomy technique described by Dega that corrects anterior, lateral, and posterior acetabular deficiencies is widely accepted for the treatment of paralytic hip dysplasia [7].

The bone quality in such patients is usually poor and fixation of the proximal femoral osteotomy by the conventional angled plate is difficult and carries the risk of mal tracking, loosening, and implant failure [8, 9].

In this study, we introduced certain modifications for the cannulated angled plate, and we hypothesized that this new system would offer significant

#### J. Clinical Orthopedics and Trauma Care

#### Copy rights @ Barakat El-Alfy, et al.

advantages over the existing systems in terms of easy application and stable fixation.

The aim of this study is to assess the results of the new modified plate for fixation of proximal femoral varus osteotomy in paralytic hip dislocation.

### **Material and Methods**

In this prospective study, 20 cases with paralytic hip dislocation were treated in our institution in the period between May 2016 and August 2020. The ages ranged from 5 to 15 with an average of 9 years. There were 12 boys and 8 girls. The mean weight of the patients was 21.9 kg (range 14-31.5 kg). The pathology was cerebral palsy in 17 cases and myelomeningocele in three cases.

Patients were evaluated clinically for the range of movement, leg length discrepancy, muscle power, and unilateral or bilateral affection. Plain radiographs were done for both hips and the acetabular index (AI), migration percentage (MP), and neck-shaft angle (NSA) were measured (Figure. 1) [10].

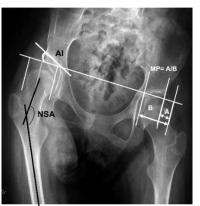

#### Figure 1: The acetabular index (AI), migration percentage (MP), and neck-shaft angle (NSA) are measured.

Preoperative planning for hip reduction and femoral osteotomy with or without pelvic osteotomy was done.

The cannulated angled plate was modified in certain ways to be more stable for fixation (Figure. 2).

• First, an interfragmentary 3.5 locked screw was designed from the shaft of the plate to the blade in an oblique direction by 30°.

This screw increases the stability of fixation and prevents further varus collapse

- Second, the 2 angle of the plate was reduced from 42.5° to 20° to decrease the prominence of the plate under the skin.
- Third, the profile of the plate was decreased from 4.5 to 3,5 to be suitable for pediatric use.

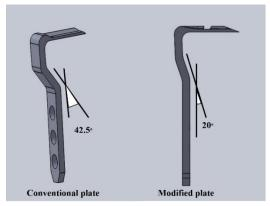

Figure 2-a: The profile of the plate was decreased from 4.5 to 3.5 and the 2<sup>nd</sup> angle of the plate was reduced from 42.5° to 20°.



Figure 2-b: An inter-fragmentary 3.5 locked screw was designed from the shaft of the plate to the blade in an oblique direction by 30°.

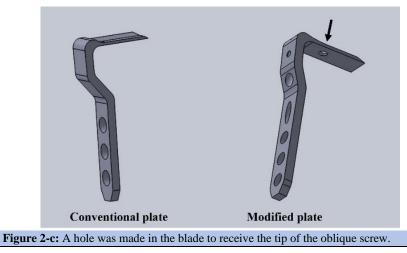

The modified plate was made of grade 4 pure titanium designed for medical application. We call it the cannulated interlocking angled plate.

All patients were treated by open reduction of the dysplastic hip, proximal femoral varus osteotomy, and pelvic osteotomy. The varus osteotomy was fixed by the modified plate in all patients. Informed consent was obtained from the patients and their relatives before surgery. The study was app39roved by the institutional review board (IRB).

#### Surgical technique

The patient was put supine on a radiolucent operative table. After preparation of the affected limb, a bikini incision was used to approach the affected hip. The interval between the iliopsoas and sartorius was developed. The lateral cutaneous nerve of the femur was identified and retracted laterally. The iliopsoas tendon was released. The reflected head of the rectus femoris was disinserted and retracted laterally to expose the anterior part of the capsule, and then a T-shaped incision was made in the capsule to expose the head. The acetabulum was cleaned from its fibrofatty tissue, and the transverse ligament of the acetabulum was incised. The head was then reduced and a capsulorrhaphy was performed. <sup>[11, 12]</sup> The proximal femur was exposed through a separate incision. A suitable point for entry of the guidewire was inserted through this point into the center of the femoral neck and confirmed on both AP and lateral radiographic projections (Fig. 3-a). Another two wires were inserted at the lesser trochanter level, making an angle equal to the

angle of correction (Fig. 3-b). The cannulated seating chisel was used to cut a track for the blade plate by gentle hammering of the chisel over the guidewire (Fig. 3-c). The varus proximal femoral osteotomy was then performed by an oscillating saw along the second and third wires. The wedge of bone with its base medially was removed and the osteotomy surfaces were coopted to correct the deformity. The plate was inserted over the guidewire after removal of the seating chisel (Fig. 3-d). The osteotomy was reduced, and the plate was fixed to the femoral shaft. First, a nonlocking screw was used to produce compression at the site of the osteotomy. Then fixation was completed by the locking screws.

The interfragmentary 3.5-locked screw was taken from the shaft of the plate to the blade in an oblique direction at  $30^{\circ}$  to give more stability for the plate and prevent backing out of the blade from the neck.

Both anteroposterior and lateral fluoroscopic projections were taken to check the plate position. The stability of fixation was tested by putting the hip in different ranges of movements. Dega pelvic osteotomy was done to correct the acetabular insufficiency (Fig. 3-e). The wound was closed in layers. The average hospital stay was 5 days. Sequential radiographs were obtained postoperatively at 6 weeks, 3 months, 6 months then every year. At the final follow-up, the acetabular index, the neck-shaft angle, and the migration percentages were measured.

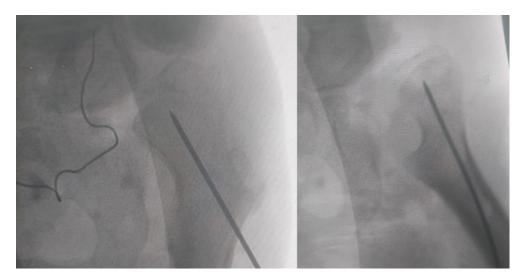

Figure 3-a: The guidewire is inserted in the center of the femoral neck and confirmed on both AP and lateral radiographic projections.

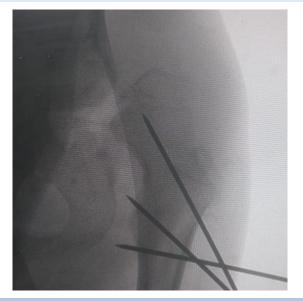

Figure 3-b: Another two wires are inserted at the lesser trochanter level, making an angle equal to the amount of correction.

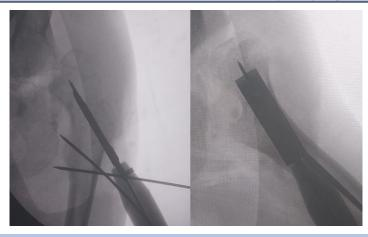

Figure 3-c: The cannulated seating chisel is used to cut a track for the blade plate by the gentle hammering of the chisel over the guidewire.

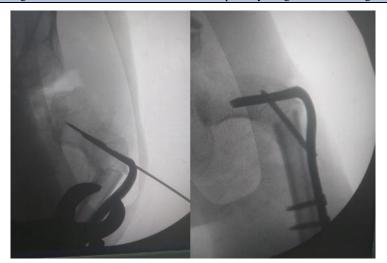

Figure 3-d: The blade plate is inserted over the guidewire and fixed to the shaft. The interfragmentary 3.5 locked screw is taken from the shaft of the plate to the blade in an oblique direction of 30°.

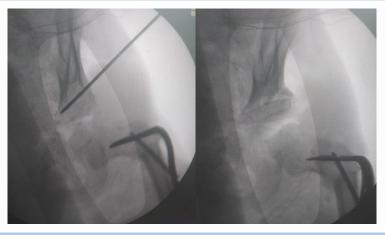

Figure 3-e: Dega pelvic osteotomy is done to correct the acetabular insufficiency.

# Results

The operative time ranged from 70 to 120 minutes with an average of 90 minutes. The average follow-up period was 19 months (range, 13 to 42

months). The time of union ranged from 1.5 to 5 months with an average of 3 months (Fig. 4). The mean preoperative NSA was  $155.6^{\circ}$  and the mean postoperative was  $110.6^{\circ}$ , with an average reduction of  $35.1^{\circ}$ .

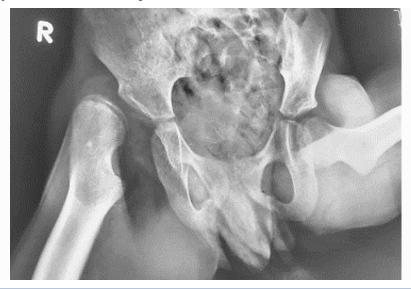

Figure 4-a: 4-year-old male patient with CP presented with paralytic dislocation of the right hip.

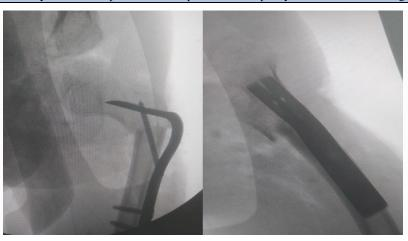

Figure 4-b: He was treated with open reduction, femoral osteotomy, and fixation by the modified plate.

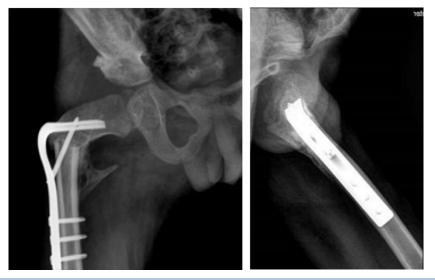

Figure 4-c: The radiographs 3 months after surgery with complete healing of the osteotomy site.

Regarding the AI, the mean reduction was  $14.38^{\circ}$ , with pre and postoperative means of  $38.03^{\circ}$  and  $23.65^{\circ}$  respectively. Also, the MP presented a mean reduction of 79%, with pre and postoperative means of 90% and 11%.

respectively. A significant difference was observed between pre and postoperative NSA and AI (p < 0.0001), as well as between pre and postoperative MP (p < 0.0001 (Table 1).

Parameters	Preoperative mean	Postoperative mean	Mean Of reduction	P value
NSA	155.6°	110.6°	35.1°	< 0.0001
AI	38.03°	23.65°	14.38°	< 0.0001
MP	90%	11%	79%	< 0.0001

NSA: neck shaft angle, AI: acetabular index, MP: migration percentage.

Table 1: Summary of radiographic indices pre and postoperative with P value.

The gait improved in the ambulant patients. The families reported improvement in the seating position and personal hygiene in all patients. Two cases were complicated by superficial wound infection, and they were treated by local wound care and systemic antibiotics. No cases were complicated by delayed unions, nonunion, skin irritation from the plate, or loss of fixation. There were no revision procedures due to implant-related complications.

## Discussion

The prevalence of paralytic hip dislocation in patients with spastic CP is directly proportional to the degree of functional impairment. Failure to identify this dislocation early may lead to significant pain, pelvic tilt, and spine deformity with severe limitations on the patients' quality of life. The population-based surveillance program was established in certain countries and resulted in a significant reduction in the incidence of hip dislocation in children with cerebral palsy [13-16].

Early surgical interference will reduce the patient's pain, improve function, and prevent further deterioration of the hip condition. Osteotomy of the proximal femur is an important step in the reconstruction of the dysplastic hip in patients with paralytic disorders [4-6]. The internal fixation device is specially adapted to the osteoporotic bone in patients with neurological diseases. Three systems of fixation are in common use for correction of proximal femoral osteotomy: AO angled blade plate, AO anterior plate, and the LCP (locked compression plate). Each one has its advantages and disadvantages [17-19].

Several studies have supported the use of fixed angle plate in the fixation of the proximal femoral osteotomy [8, 20].

Although good, many complications had been reported with the conventional fixed-angle blade plates. These complications may be early as wrong direction or loosening of the blade within the neck of the femur or late such as delayed union, nonunion, avascular necrosis, backing out of the plate, fractures under the plate, and periarticular osteophytes. These ossifications may result in bone bridges which may cause severe stiffness and deformities [8, 9].

Mal-tracking of the blade in the neck femur is a common complication with the conventional plate. Grant and colleagues described the cannulated blade plate in 1990 to avoid this complication. The guidewire must be inserted properly, and the seating Chesil and the plate will follow it without mal tracking [21, 22].

In this study, we introduced certain modifications for the cannulated angled blade plate to increase its stability for fixation (Table 2).

Items	Conventional	Modified
Profile	4.5mm	3.5mm
Interfragmentary screw	absent	present
1 <sup>st</sup> angle	90°	90°
2 <sup>nd</sup> angle	42.5°	20°
Screw	4.5mm	3.5mm
Length of blade	35, 40, 45, 50mm	35, 45, 50mm
Length of shaft	73.85mm	81.82mm

**Table 2:** Comparison between conventional and modified angled plate.

#### J. Clinical Orthopedics and Trauma Care

#### Copy rights @ Barakat El-Alfy, et al.

The modified plate was used for fixation of proximal femoral varus osteotomy in the surgical management of paralytic hip dislocation in 20 patients. The osteotomy site united in all patients and the average time of union was 3 months. There was a significant reduction in the radiological parameters in all cases postoperatively. The hip joint remained stable

throughout the period of follow-up without further dislocation or subluxation (Fig. 5). No cases were complicated by nonunion, backing out of the blade, or implant failure which reflect the stability of the construct. No skin irritation was observed in the trochanteric region from the plate.

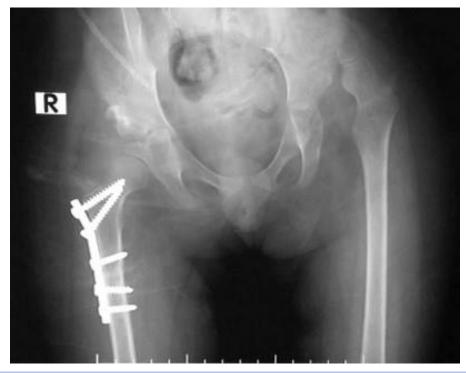

Figure 5-a: 5-year-old girl with myelomeningocele presented by bilateral hip dislocations. The right side was treated surgically before.

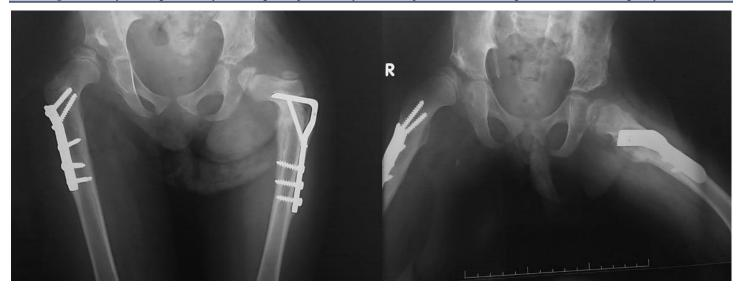

Figure 5-b: The radiographs 6 months after surgical treatment of the left side by pelvic osteotomy, femoral osteotomy, and fixation by the modified angled plate.

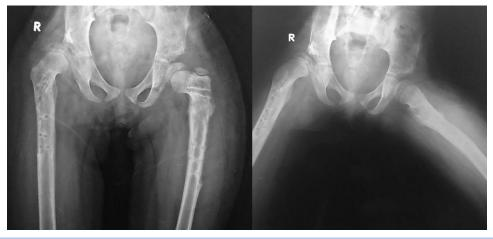

Figure 5-c: The radiographs after removal of the implant 3 years after surgery. The left hip is still reduced and stable.

Because of the poor nutrition state and poor walking ability of children with the paralytic disorder, the bone is usually osteoporotic and the problem of implant failure especially backing out of the plate is common. Several trials were done to increase the degree of fixation stability in those patients. Some authors used the locking plate and others take an interfragmentary screw from proximal to distal fragments outside the plate after proximal femoral varus osteotomy. <sup>[8, 19]</sup> In this study we designed an interfragmentary 3.5 locked screw from the shaft of the plate to its blade in an oblique direction of 30°. This screw has many advantages as it fixes both the proximal and distal bone fragments to each other and the plate blade. It prevents backing out of the plate. Also, it supports the blade and prevents further varus collapse.

Reduction of the second angle of the plate from 42.5 degrees to 20 degrees decreases the prominence of the plate under the skin and still produces medialization of the distal fragment which is required in such cases.

## Conclusion

The new angled plat (cannulated interlocking blade plate  $90^{\circ}$ ) offers great advantages over the conventional plate in terms of easy application, high stability, short operative time, and decreased prominence under the skin. This study's clinical and radiological results favor using this plate in the fixation of proximal femoral osteotomy in paralytic hip dislocation.

# **Declaration of conflicting interests**

The authors declared no potential conflicts of interest with respect to the research, authorship, and/or publication of this article.

## Funding

The authors received no financial support for the research, authorship, and/or publication of this article.

## References

- 1. Terjesen T. (2012). The natural history of hip development in cerebral palsy. Dev Med Child Neurol 54(10): 95:1-7.
- Bagg MR, Farber J, Miller F. (1993). Long-term follow-up of hip subluxation in cerebral palsy patients. J Pediatr Orthop1993; 13:32-36.
- 3. Baghdadi T, Abdi R, Bashi RZ, Aslani H. (2016). Surgical Management of Hip Problems in Myelomeningocele: A Review Article. Arch Bone Jt Surg, 4(3): 197-203.
- DiFazio R, Shore B, Vessey JA, Miller PE, Snyder BD. (2016). Effect of hip reconstructive surgery on health-related quality of life of non-ambulatory children with cerebral palsy. J Bone Joint Surg Am, 98(14):1190-1198.28.
- 5. Flynn JM, Miller F. (2002). Management of hip disorders in

Auctores Publishing LLC – Volume 5(1)-050 www.auctoresonline.org ISSN: 2694-0248

patients with cerebral palsy. J Am Acad Orthop Surg 10(3):198-209.

- 6. Settecerri JJ, Karol LA. (2000). Effectiveness of femoral varus osteotomy in patients with cerebral palsy. J Pediatr Orthop, 20(6):776-780.
- Karlen JW, Skaggs DL, Ramachandran M, Kay R. (2009). The Dega osteotomy: a versatile osteotomy in the treatment of developmental and neuromuscular hip pathology. J Pediatr Orthop, 29:676-682.
- 8. M'sabah DL, Assi C, Cottalorda J. (2013). Proximal femoral osteotomies in children. Orth Trauma Surg Res, 99:171-186.
- 9. Rutz E, Brunner R. (2010). The pediatric LCP hip plate for fixation of proximal femoral osteotomy in cerebral palsy and severe osteoporosis. J Pediatr Orthop, 30:726-731.
- Parrott J, Boyd RN, Dobson F, Lancaster A, Love S, Oates J et al. (2002). Hip displacement in spastic cerebral palsy: Repeatability of radiologic measurement. J Pediatr Orthop 22:660-667.
- Graham HK, Thomason P, Novacheck TF. (2014). Cerebral Palsy. In: Weinstein SL, Flynn JM (eds) Lovell and Winter's pediatric orthopaedics, 7th edn. Philadelphia: Wolters Kluwer, 484-554.
- Castañeda P, Masrouha KZ, Ruiz CV, Moscona-Mishy L. (2018). Outcomes following open reduction for late-presenting developmental dysplasia of the hip. J Child Orthop 12:323-330.
- Soo B, Howard J, Boyd R, Reid S, Lanigan A, Wolfe R et al. (20016). Hip displacement in cerebral palsy. J Bone Joint Surg Am, 88(1):121-129.2.
- Connelly A, Flett P, Graham HK, Oates J. (2009). Hip surveillance in Tasmanian children with cerebral palsy. J Paediatr Child Health, 45:(7-8):437-443.
- Hagglund G, Alriksson-Schmidt A, Rodby-Bousquet E, WagnerP, Westbom L. (2014). Prevention of dislocation of the hip in children with cerebral palsy: 20-year results of a population-based prevention program. Bone Joint J 96(11):1546-1552.
- Hägglund G, Lauge-Pedersen H, Wagner P. (2007). Characteristics of children with hip displacement in cerebral palsy. BMC Musculoskelet Disord,8:101.
- 17. Hau R, Dickens DRV, Nattrass GR, O'Sullivan M, Torode IP, Graham HK. (2000). Which implant for proximal femoral osteotomy in children? A comparison of the AO (ASIF) 90\_ fixed angle blade plate and the Richards intermediate hip screw. J Pediatr Orthop,20:336-343.
- Schutz M, Sudkamp NP. (2003). Revolution in plate osteosynthesis: new internal fixator systems. J Orthop Sci, 8:252-258.

- Khouri N, Khalife R, Desailly E, Thevenin-Lemoine C, Damsin JP. (2010). Proximal femoral osteotomy in neurologic pediatric hips using the Locking Compression Plate. J Pediatr Orthop, 30:825-831.
- Beauchesne R, Miller F, & Moseley C. (1992). Proximal femoral osteotomy using the AO fixed-angle blade plate. J Pediatr Orthop, 12(6):735-740.
- 21. Grant AD, Lehman WB, Strongwater AM, Atar D. (1990).

Cannulated blade plate for proximal femorsal varus osteotomy. Clin Orthop Rel Res, 259:111-113 13.

 Poul J, Urbasek K, Rocak K. (2013). Exactness of correction of proximal femoral deformities using conventional angled blade plates and the cannulated paediatric osteotomy system. Comparison of two methods. Acta Chir Orthop Traumatol Czech, 0:43-46.



This work is licensed under Creative Commons Attribution 4.0 License

To Submit Your Article Click Here:

Submit Manuscript



- Ready to submit your research? Choose Auctores and benefit from:
  - fast, convenient online submission
  - > rigorous peer review by experienced research in your field
  - rapid publication on acceptance
  - > authors retain copyrights
  - > unique DOI for all articles
  - immediate, unrestricted online access

At Auctores, research is always in progress.

Learn more <u>https://auctoresonline.org/journals/journal-of-thoracic-disease-and-</u> cardiothoracic-surgery