Globalize your Research

**Open Access** 

**Clinical Orthopedics and Trauma Care** 

Tsybin Aleksandr Vladimirovich \*

**Research Article** 

# ASPID classification of post-Traumatic Acetabular Deformities in Primary total hip Arthroplasty

Tsybin Aleksandr Vladimirovich \* and V.V. Lubchak

\* Vreden National Medical Research Center of Traumatology and Orthopedics

**\*Corresponding Author:** Tsybin Aleksandr Vladimirovich, Vreden National Medical Research Center of Traumatology and Orthopedics.

# Received Date: December 13, 2021; Accepted Date: December 20, 2021; Published Date: December 27, 2021

**Citation:** Tsybin Aleksandr Vladimirovich, V.V. Lubchak (2021). ASPID classification of post-Traumatic Acetabular Deformities in Primary total hip Arthroplasty. J. Clinical Orthopedics and Trauma Care, 3(2); **DOI**:10.31579/2694-0248/022

**Copyright:** © 2021 Tsybin Aleksandr Vladimirovich. This is an open-access article distributed under the terms of the Creative Commons Attribution License, which permits unrestricted use, distribution, and reproduction in any medium, provided the original author and source are credited.

### Abstract

Total hip arthroplasty (THA) is a successful surgical procedure that allows to quickly relieve pain, restore joint function and improve the quality of life of patients. The results of arthroplasty in patients with consequences of acetabular fractures are worse in comparison with other causes.

Material and Methods. We evaluated 117 computed tomograms with post-traumatic changes in the acetabulum. 241 displacements of the walls of the acetabulum were revealed and analyzed. All cases were separated according to three criteria: localization, degree of displacement and present or absence of pelvic discontinuity. It was revealed that the number of cases with a displacement of the walls by 5-6 mm significantly fewer than cases with an offset from 0 to 4 and more than 6 mm, thus, these groups are isolated from each other. It can also be seen that the number of cases with a wall displacement of more than 15 mm is significantly greater than other cases, which also allows isolate this group.

Results. Based on the data obtained, an original ASPID classification of post-traumatic acetabular deformities was proposed, based on the localization of the deformity, the degree of displacement and the state of the pelvis. Based on the analysis of the literature and our own experience, an algorithm for choosing surgical options for implantation of the acetabular component, depending on the deformity, is proposed. The alphanumeric code used in the classification is universal, allows you to personalize each specific case and easily analyze the databases to assess the results of arthroplasty.

Key words: acetabulum; posttraumatic deformity; total hip arthroplasty; aspid

## Introduction

Total hip arthroplasty (THA) is a successful surgical procedure that allows to quickly relieve pain, restore joint function and improve the quality of life of patients. Hip arthroplasty has a history of more than fiftyyears and therefore the indications, contraindications and long-term results are widely described in the publications and registries of arthroplasty.

According to the literature, the results of arthroplasty in patients with consequences of acetabular fractures are worse in comparison with other causes. Stibolt et al (2018) note a relatively high rate of complications after primary arthroplasty in patients with consequences of acetabular fractures [1]. In a review publication, Hamlin et al. (2017) point out the lack of data on the results of primary arthroplasty in patients afteracetabular fractures. The authors of the article suggest that the lack of comprehensive data on the results of primary arthroplasty in patients aftertrauma to the acetabulum may be associated with a relatively small number of cases with this pathology (about 10%), but requires study in order to improve the results [2]. Stibolt

(2018), made a systematic review of 1830 publications and notes a 10-year survival rate of an endoprosthesis in patients of this group of 83.74%, which is also lower incomparison with the results of primary arthroplasty for other causes [1].

In Russia, there were some attempts to develop a systematic approach tototal arthroplasty for post-traumatic deformities of the acetabulum, but did not find widespread use [3; 4].

Analysis of literature on primary hip arthroplasty indicates the absence of a generally accepted system assessment of post-traumatic acetabular deformities, which in turn makes it extremely difficult both to analyze the results of primary arthroplasty in this group of patients, and to develop a systematic approach to choosing surgical strategy.

### **Material and methods**

According to the endoprosthetics register of Russian Vreden register of

that post-traumatic deformities of the walls of the acetabulum werepresent in 313 cases (27%). Of which computer preoperative tomograms of the pelvis were performed in 117 patients. Thus, based on the inclusion criteria for further analysis, we used 117 cases of primary THA with post-traumatic deformities of the walls of the acetabulum. In this sample, the number of men significantly exceeds the number of women (80 men, 37 women), the age of patient's ranges from 43 to 76 years, the average agewas  $59 \pm 7$  years. Of these, 9 cases (8%) were in combination with pelvicdiscontinuity.

When measuring the degree of displacement during post-processing of axial slices obtained after CT, multiplanar reconstructions of images were performed in three perpendicular planes with additional control of the initial position of the pelvis using 3D reconstructions. The displacement

arthroplasty, in the period from 2013 to 2018, 1157 primary hip arthroplasties were performed for post-traumatic coxarthrosis (after hip and acetabular fractures). When analyzing medical records, it was found

of the fragments (walls) was measured between two parallel planes (lines) passing tangentially to the most distant points of the deformation contour resulting from the displacement of the fragments. To describe the localization of deformities, we used the main surgical landmarks of the acetabulum: the anterior (A), superior (S), posterior (P) and internal (I) walls, which in the Latin alphabet, based on the first letters of thelandmarks names, made it possible to form the abbreviation ASPID (anterior, superior, posterior, internal walls, D - pelvic discontinuity) [5].

#### Results

When analyzing computed tomograms, it was determined that in total in 117 cases we were considering, 241 displacements of the walls of the acetabulum were revealed (Table 1).

Displacement	Absolute value	% of the total number of
(walls)		displacements
Anterior (A)	41	17
Superior (S)	86	36
Posterior (P)	59	24
Medial or internal (I)	55	23
Total	241	100

**Table 1.** The total number of displacements of the walls of the acetabulum.

Then we analyzed the distribution of values (mm) separately for each wall of the acetabulum. The average displacement values have also been determined (fig. 1).

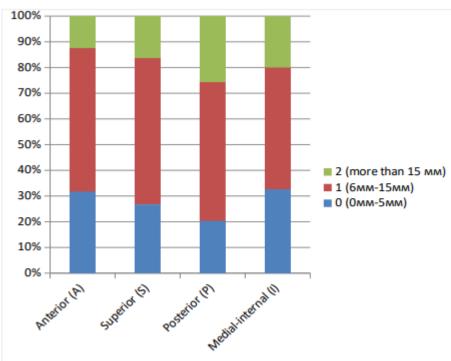

Figure 1. Frequency of occurrence of degrees of displacement of the walls of the acetabulum.

In 12 cases (1%) out of 117, a simultaneous displacement of all four walls of the acetabulum was revealed. The average displacement of the walls in these cases is presented in Table 3.

А, мм	S, мм	Р, мм	I, мм
11	9	11	10

**Table 2.** Average displacement of the walls in 12 cases of combined deformity.

Based on the table compiled during the description and analysis of tomograms of patients with post-traumatic acetabular deformities, the distribution of values displacement values in mm was analyzed separately for each wall. As a result of the analysis, it was revealed that the number of cases with a displacement of the walls by 5-6 mm significantly fewer than cases with an offset from 0 to 4 and more than 6 mm, thus, these groups are isolated from each other. It can also be seen that the number of

cases with a wall displacement of more than 15 mm is significantly greater than other cases, which also allows isolate this group. Based on the analysis of the data obtained, we have developed three degrees of displacement for each wall of the acetabulum: 0 degree - 0-5 mm, 1 degree - 6–15 mm, grade 2 - more than 15 mm. Based on the data obtained, we proposed an original ASPID classification of post-traumatic acetabular deformities (Figure 2).

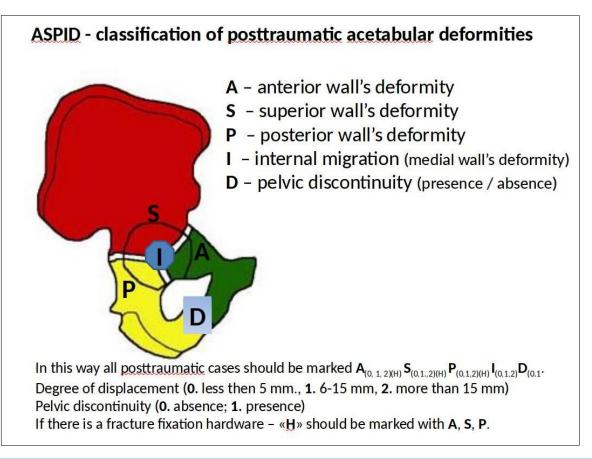



The analysis of publications on hip arthroplasty in patients with consequences of acetabular fractures [6,7,8,9,10,11,12,13,14,15,16,17,18,19,20,21,22,23,24,25] was carried out. Based on the analysis of publications and our own experience in THA, we proposed an algorithm for choosing surgical options depending on the deformation of the acetabulum [26, 27].

According to the proposed algorithm, the necessary options for implantation of the acetabular component are selected based on the table, taking into account the alphanumeric code in each specific case.

#### Discussion

In our opinion, the presented assessment system and the display of acetabular deformity by an alphanumeric code makes it possible to accurately describe the indicated changes in the support structures, to note the presence of hardware and the state of pelvis (pelvic discontinuity).

In our opinion, this gives a fairly complete picture of the acetabulum for preoperative planning. On the one hand, the proposed classificationallows you to personalize data for the most accurate planning the operation, on the other hand, the presence of an alphanumeric formula allows you to collect and structure data for statistical processing, which, in turn, may be a key factor for the further development of an algorithm for choosing surgical tactics. Currently, the proposed classification is used to form the base data and analysis of the results of primary arthroplasty in patients with post-traumatic acetabular deformities. The use of an alphanumeric code greatly facilitates the formation of a sufficiently detailed database indicating the state of each wall of the acetabulum, the presence of hardware and the state of the pelvic ring of the operation, which in the future will make it possible to analyze in detail a set of factors that may be the reasons for aseptic loosening of the acetabular component of the endoprosthesis. The basic principles of the algorithm for the selection of surgical strategy according to the localization and degree of displacement of the acetabular walls, in our opinion, the congruence of the standard hemispherical acetabular cup. In addition, such an algorithm is based on the general principles of THA and should take into account the use of additional options, starting with autologous bone grafting, additional fixation of the component with screws, the use of trabecular metal augments and custome made implants, which in some cases are extremely necessary. In the future, a multicenter study is planned to assess the effectiveness of the ASPID classification, correction of the algorithm and, provided the study is successfully completed, the proposed assessment system can be introduced into the practice of orthopedic surgeons.

#### References

- Stibolt R., Patel H., Huntley S., Lehtonen E., Shah A., Naranje S. Total hip arthroplasty for posttraumatic osteoarthritis following acetabular fracture: A systematic review of characteristics, outcomes, and complications. Chinese Journal of Traumatology. Volume 21, Issue 3, June 2018, Pages 176-181.
- Hamlin K., Lazaraviciute G., Koullouros M., Chouari T., Stevenson I.M., Hamilton S.W. Should total hip arthroplasty be performed acutely in the treatment of acetabular fractures in elderly or used as a salvage procedure only? Indian J Orthop. 2017 Jul-Aug; 51 (4): 421-433.doi: 10.4103 / ortho.IJOrtho\_138\_16.
- Tikhilov R.M., Shubnyakov I.I., Chiladze I.T., Pliev D.G., Shorustamov M.T., Artyukh V.A., Ambrosenkov A.V., Bliznyukov V.V., Myasoedov A.A. Choise of surgical approach for acetabular component's implantation using current classification for arthritis following acetabular fracture. Traumatology and orthopedics of Russia. Vol. 17, No 2 (2011). Pages 37-43.
- 4. Milyukov A.Yu. Classification of acetabular injuries. Medicine and education in Siberia. 2012. № 2. P. 53-54.
- 5 Tsybin A.V., Lyubchak V.V., Sivkov V.S., Shilnikov V.A., Malygin R.V., Shubnyakov M.I., Bashinsky O.A., Akhmedilov M.A. STRUCTURE OF DEFORMATION OF THE VALVE CAVITY WALLS DURING POSTTRAUMATIC COXARTHROSIS Modern problems of science and education. URL: 2021. No. 3. https: //science-education.ru/ru/article/view? Id = 30848 (date of access: 09.12.2021.
- Giannoudis P.V., Grotz M.R., Papakostidis C. Operative treatment of displaced fractures of the acetabulum. A metaanalysis. J Bone Jt Surg Br. 2005;87:2–9.
- 7. Tonetti J., Jouffroy P., Pelvis-Acetabulum Club Recent progress in the diagnosis and treatment of pelvic ring and acetabular fracture. Orthop Traumatol Surg Res. 2017;103:631–632.
- 8. Firoozabadi R., Cross W.W., Krieg J.C. Acetabular fractures in the senior population-epidemiology, mortality and treatments. Arch Bone Jt Surg. 2017;5:96–102.
- Chu X.B., Tong P.J., Zhang J.H. Total hip arthroplasty for the post-traumatic osteoarthritis after open reduction and internal fixation of acetabular fracture. Zhonghua Wai Ke Za Zhi. 2010;48:1097–1100.
- Zhang J., Ling J., Liu H. Short-term effectiveness of total hip arthroplasty for post-traumatic osteoarthritis secondary to acetabular fracture. Zhongguo Xiu Fu Chong Jian Wai Ke Za Zhi. 2013;27:990–993.
- 11. Yu L., Zhang C., Guo T. Middle and long-term results of total hip arthroplasties for secondary post-traumatic arthritis and femoral head necrosis after acetabular fractures. Zhong Guo Gu Shang. 2016;29:109–113.
- 12. D'Imporzano M., Pierannunzii L., Fadigati P. Total hip arthroplasty after acetabular fracture. Minerva Ortop Traumatol. 2003;54:111–118.
- 13. Pavelka T., Linhart M., Houček P. Hip joint arthroplasty following surgical treatment of acetabular fracture. Acta Chir Orthop Traumatol Cech. 2006;73:268–274.

Boudissa M., Ruatti S., Kerschbaumer G. Part 2: outcome of acetabular fractures and associated prognostic factors—a tenyear retrospective study of one hundred and fifty six operated cases with open reduction and internal fixation. Int Orthop. 2016;40:2151–2156.

- 15. Enocson A., Blomfeldt R. Acetabular fractures in the elderly treated with a primary burch-schneider reinforcement ring, autologous bone graft, and a total hip arthroplasty: a prospective study with a 4-year follow-up. J Orthop Trauma. 2014;28:330–337.
- Ortega-Briones A., Smith S., Rickman M. Acetabular fractures in the elderly: midterm outcomes of column stabilisation and primary arthroplasty. BioMed Res Int. 2017;2017:4651518.
- 17. Rickman M., Young J., Trompeter A. Managing acetabular fractures in the elderly with fixation and primary arthroplasty: aiming for early weightbearing. Clin Orthop Relat Res. 2014;472:3375–3382.
- Salama W., Mousa S., Khalefa A. Simultaneous open reduction and internal fixation and total hip arthroplasty for the treatment of osteoporotic acetabular fractures. Int Orthop. 2017;41:181– 189.
- Khurana S., Nobel T.B., Merkow J.S. Total hip arthroplasty for posttraumatic osteoarthritis of the hip fares worse than THA for primary osteoarthritis. Am J Orthop. 2015;44:321–325.
- Morison Z., Moojen D.J., Nauth A. Total hip arthroplasty after acetabular fracture is associated with lower survivorship and more complications. Clin Orthop Relat Res. 2016;474:392– 398.
- Zhang L., Zhou Y., Li Y. Total hip arthroplasty for failed treatment of acetabular fractures: a 5-year follow-up study. J Arthroplasty. 2011;26:1189–1193.
- 22. Lizaur-Utrilla A., Sanz-Reig J., Serna-Berna R. Cementless acetabular reconstruction after acetabular fracture: a prospective, matched-cohort study. J Trauma Acute Care Surg. 2012;73:232–238.
- Ranawat A., Zelken J., Helfet D. Total hip arthroplasty for posttraumatic arthritis after acetabular fracture. J Arthroplasty. 2009;24:759–767.
- 24. Bellabarba C., Berger R.A., Bentley C.D. Cementless acetabular reconstruction after acetabular fracture. J Bone Jt Surg Am. 2001;83-A:868–876.
- 25. Makridis K.G., Obakponovwe O., Bobak P. Total hip arthroplasty after acetabular fracture: incidence of complications, reoperation rates and functional outcomes: evidence today. J Arthroplasty. 2014;29:1983–1990.
- 26. Russian Federeation Patent of 28.12.2020 RU 2739674 C1. A method for choosing surgical tactics depending on the degree of deformation of the acetabulum and the state of integrity of the pelvic ring patients with post-traumatic coxarthrosis Authors: Tsybin A.V., Tikhilov R.M., Denisov A.O., Akhmedov B.A., Bashinsky O.A., Akhmedilov M.A., Lyubchak V.V., Sushkov I.V., Azizova L.A., Shilnikov V.A. Application No. 2020113178/14 (022255).
- 27. Russian Federeation Patent of 01.12.2021 RU 2021622729. Surgical tactics depending on the degree of deformation of the acetabulum according to the ASPID classification. Tsybin A.V.

14.