

# **Journal of Surgical Case Reports and Images**

**García Cañas Rafael \*** 

Open Access Case Report

# An Extremely Rare Case Report of a Retroperitoneal Hernia Following Spinal Surgery

García Cañas Rafael 1\*, Rodríguez Moro Carlos¹, Bernácer López José Luis¹, Cobo Soriano Javier¹, Areta Jiménez Francisco Javier¹, Álvarez-Sala Walther Fernando¹

<sup>1</sup>Unidad de Patología Vertebral. Hospital Ruber Internacional. Madrid (Spain).

\*Corresponding Author: García Cañas Rafael, Unidad de Patología Vertebral. Hospital Ruber Internacional. Madrid (Spain).

Received Date: November 01, 2021; Accepted Date: November 25, 2021; Published Date: January 06, 2022

**Citation:** García C Rafael, Rodríguez M Carlos, Bernácer López J Luis, Cobo S Javier, Areta J Francisco Javier, et al. (2022) An Extremely Rare Case Report of a Retroperitoneal Hernia Following Spinal Surgery Literature. *J. Surgical Case Reports and Images* 5(2); DOI: 10.31579/2690-1897/102

**Copyright:** © 2022 García Cañas Rafael. This is an open access article distributed under the Creative Commons Attribution License, which permits unrestricted use, distribution, and reproduction in any medium, provided the original work is properly cited.

#### **Abstract**

**Introduction:** Retroperitoneal hernias are extremely rare lumbar wall defects. Secondary hernias can occur after previous flank surgeries, infection or trauma. There is a paucity of literature regarding lumbar incisional hernias, most of them related to lateral approaches to the spine.

Research Question: The objective of this article is to report a rare case of a retroperitoneal hernia following spinal surgery.

**Material and Methods:** We review a rare presentation of a symptomatic acquired retroperitoneal hernia following several posterior lumbar spine approaches. An extensive literature review regarding retroperitoneal hernia and its relation to spinal surgery was performed.

**Results:** A successful hernia repair suturing the transversalis fascia to the middle layer of the thoracolumbar fascia using a biological mesh was performed, with resolution of the hernia symptoms.

**Discussion and Conclusion:** Although retroperitoneal hernias are extremely rare, we must emphasize the importance of an adequate surgical exposure in order to preserve the retroperitoneal and thoracolumbar fasciae as biological barriers during surgical approaches to the spine.

**Keywords:** retroperitoneal hernia; posterior approach; hernia; spine surgery; postoperative complications

#### Introduction

Different surgical approaches have been developed to exposure lumbar spine, among which are the anterior approaches, the oblique and transpsoas retroperitoneal lateral approaches, or the posterior approach, this being the most commonly used at present.

One of the main advantages of the posterior approach is that allows an easy access to multiple levels for surgical procedures with a single incision. Furthermore, it is considered a versatile exposure through which many procedures can be performed. In the lumbar and thoracic spine, the posterior approach and its variants can even provide adequate exposure of the anterior part of the vertebral bodies, as has been described in surgery for spinal tumors [1], trauma and deformities[2].

The posterior surgical approach to the lumbar spine results in fewer complications than other approaches. Furthermore, few complications are directly attributable or unique to the posterior approach. Among the most frequent complications associated with this approach are excessive blood loss due to injury to vascular structures originating from subdermal vascular plexus, perforating segmental arteries, muscle, bone, and

epidural venous plexus; surgical site infections, with has an estimated incidence of 1.0% to 12.0%[3]; epidural hematoma and its potentially devastating sequelae[4]; or wrong-level surgery, which prevalence has been estimated to be 1 in 3110 surgeries[5].

While hernias of the lumbar wall are a rare entity [6], and although spinal surgery has been described as a possible iatrogenic cause of them[7–9], however, there are no documented cases of retroperitoneal hernias secondary to a posterior approach of the lumbar spine.

Here we report a case of herniation of the retroperitoneal content into the paravertebral space following several posterior lumbar spine approaches. We present the following case in accordance with the CARE reporting checklist.

## **Case Presentation**

An obese Caucasian (BMI 32) 47 year-old female presented with severe non-specific low back pain, causing disability, that got worse with the Valsalva maneuver, and not responding to conservative treatment and opioid analgesics. The patient had no significant past medical history. She

had a past surgical history of two spine surgeries including posterior spinal canal decompression with screw fixation from L2 to L5, and a second revision surgery removing previous instrumentation followed by instrumented posterolateral spinal fusion from L2 to L5.

Our patient did not present clinical signs or laboratory parameters suggestive of infection. As well as, no signs of stenosis, degenerative

disease of the adjacent levels, or segmental vertebral instabilities were found. The instrumentation hardware was correctly positioned, and no signs of loosening or failure were observed. An MRI was obtained and demonstrated a lumbar hernia into the left paravertebral space containing retroperitoneal fat with no sign of incarceration or ischemia, with a fluid collection extend from level L3 to L5 (Figure 1).

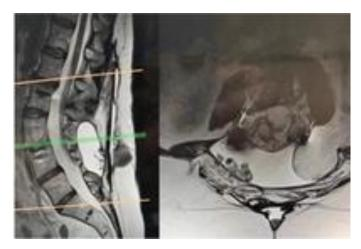

Figure 1. Preoperative MRI demonstrating a hernia defect containing retroperitoneal fat. A. Thecal sac; B. Retroperitoneal fat; C. Fluid collection.

The patient underwent elective open drainage of fluid collection and the repair of transversalis fascia and the middle layer of the thoracolumbar fascia using a biological mesh derived from human extracellular matrix (Figure 2). The patient recovered well and was discharged on postoperative day five. At the time of publication there has been no hernia recurrence.

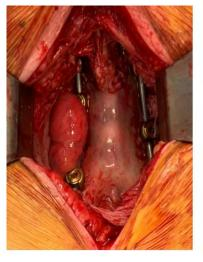

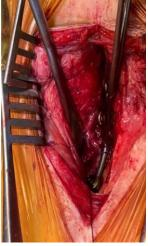

Figure 2. Intraoperative photographs. Left: retroperitoneal hernia into the paravertebral space; A. Retroperitoneal fat; B. Thecal sac. Right: the defect after reduction of the hernia contents

# **Discussion**

Retroperitoneal hernias are exceedingly rare, posterolateral, parietal wall defect in the lumbar region containing retroperitoneal fat or viscera[10]. Retroperitoneal hernia are included in the group of lumbar hernias, with less than 400 cases reported in the literature and account for 2% of all abdominal wall hernias[11, 12].

They can be classified anatomically into superior or inferior lumbar hernias based on two well-defined areas of weakness. The superior lumbar triangle, describe by Grynfetl in 1886[13], and the inferior lumbar triangle or Petit triangle, first described in 1783[14, 15]. Herniation occurs more commonly in the superior triangle as it has a greater surface area

compared to the inferior triangle, the reason why Grynfelt-Lesshaft hernias are much more common than Petit hernias[16].

In addition to the anatomic classification, lumbar hernias can further be categorized as congenital and acquired, which make up 20% and 80% of lumbar hernias, respectively[17]. On the one hand, congenital lumbar hernias are usually diagnosed during the pediatric age, and are most often associated with other congenital anomalies such as the lumbocostovertebral syndrome[18, 19], although it has been reported with neural tube defects such as spina bifida[20]. On the other hand, acquired lumbar hernias can be primary or secondary[17]. Primary acquired lumbar hernias are more common, comprising 55% of all lumbar hernias[17]. Risk factors for developing a primary hernia are obesity, connective tissue disease, poor nutritional status, and conditions that

increase intra-abdominal pressure, as the persistent cough[21]. Secondary lumbar hernias are either iatrogenic, traumatic, or following recurrent infection or inflammation process[22], and account for 25% of acquired lumbar hernias[13].

Lumbar hernias can lead to intestinal obstruction and intestinal strangulation after delayed diagnosis due to atypical clinical symptoms. Although strangulation of abdominal contents through a lumbar hernia is a very rare condition, with no more than 30 cases reported in the literature [23], the failure to resolve the obstructed circulation can be lifethreatening because of intestinal necrosis.

Although post-traumatic lumbar wall herniations are relatively rare injuries, they should be suspected in patients with high-energy torso injuries[24]. In this sense, the only case of retroperitoneal hernia secondary to a lumbar vertebral fracture was described by Huang et al. in a patient who had suffered a traffic accident [25].

Most of the iatrogenic retroperitoneal hernias described in the literature have been related to injury to the retroperitoneal fascia in renal transplant surgery[26], retroperitoneal nephrectomies[27], radical cystectomy[28], or obtaining bone graft from the iliac crest[29], among others. However, hardly any cases of retroperitoneal hernias have been reported in the context of spinal surgery, and most of them are incisional hernias associated with lateral approaches to the thoracolumbar spine[9], whose usual clinical presentation is a bulging mass at the their lateral incision site. Although some authors suggest that its true incidence may be underestimated [30], only twenty three cases of incisional hernias have been described as a consequence of a lateral approach to the spine [30-35]. Most patients complained of a bulging mass at their lateral incision site. Furthermore, it should be noted the work published by Colosimo et at., in which to date is the only reported case of a patient with recurrent small bowel obstruction caused by a symptomatic retroperitoneal hernia secondary to anterior retroperitoneal lumbar spinal exposure[7].

In the surgical anatomy of the abdominal retroperitoneal spaces, the thoracolumbar fascia separate the paraspinal muscles from the muscles of the posterior abdominal wall and its middle layer is attached to the tips of the transverse processes of the lumbar vertebrae and extends laterally behind the quadratus lumborum [36], while the transversalis fascia forms the outer stratum of the retroperitoneal fascia, which lies deep to the transversus abdominis muscle and superficial to the preperitoneal fat and peritoneum [37]. Besides, some texts include the fascia of the psoas muscle with the transversalis fascia [38].

Therefore, and apart from the lateral approach surgery, which is fundamentally a retroperitoneal approach where there is a potential risk to damage intra- and retroperitoneal structures due to a close relationship between the surgical approach and the retroperitoneal fascia, in posterolateral fusion techniques in which a decortication of the transverse processes of the lumbar vertebrae is performed, there may be a risk of damaging the thoracolumbar and transversalis fasciae at the time of their dissection and surgical exposure, especially in those patients with paravertebral muscle atrophy and fatty degeneration. In fact, and similarly to our case, posterolateral fusion has been demonstrated as the most invasive procedure of the paraspinal muscles whose damage during lumbar back surgery may be one of the most important factors that causes atrophy of the muscles [39].

## **Conclusion**

Based on our findings and to our knowledge, this is the only case report of a retroperitoneal hernia as a complication of a direct posterior lumbar spinal exposure.

Although the complication in this patient was extremely rare, we must emphasize the importance of an adequate surgical exposure in order to preserve the retroperitoneal and thoracolumbar fasciae as biological barriers during surgical approaches to the spine.

#### References

- Hsieh PC, Li KW, Sciubba DM, Suk I, Wolinsky JP, Gokaslan ZL (2009) Posterior-only approach for total en bloc spondylectomy for malignant primary spinal neoplasms: Anatomic considerations and operative nuances. Neurosurgery.
- Zhou C, Liu L, Song Y, Liu H, Li T, Gong Q, Zeng J, Kong Q (2011) Anterior and posterior vertebral column resection for severe and rigid idiopathic scoliosis. Eur Spine J 20:1728– 1734
- Fang A, Hu SS, Endres N, Bradford DS (2005) Risk factors for infection after spinal surgery. Spine (Phila Pa 1976) 30:1460– 1465.
- Sokolowski MJ, Garvey TA, Perl J, Sokolowski MS, Cho W, Mehbod AA, Dykes DC, Transfeldt EE (2008) Prospective study of postoperative lumbar epidural hematoma: Incidence and risk factors. Spine (Phila Pa 1976) 33:108–113.
- Devine J, Chutkan N, Norvell DC, Dettori JR (2010) Avoiding wrong site surgery: A systematic review. Spine (Phila Pa 1976) 35:S28–S36.
- Sanders JVS, Cavalcante JB, Lucena JD de, Costa Sobrinho OP da, Pereira IR, Brito HM de, Pessoa RS, Dos Santos JCC, Cerqueira GS, Gondim DV, Façanha JEB, Gusmão JNFM, Figueiredo IG de A, Da Silva FRO, Scafuri AG (2017) Clinical And Surgical Anatomy Of Lumbar Hernia: A Review. Int Arch Med 10:1–14.
- Colosimo C, Ismail N, Schoeff J, Geiger C, Lundy D (2018) Rare documented case report of a retroperitoneal hernia as a complication to an anterior retroperitoneal spinal exposure. Int J Surg Case Rep 53:309–311.
- 8. Bini R, Fontana D, Longo A, Manconi P, Leli R (2014) Repair of diaphragmatic hernia following spinal surgery by laparoscopic mesh application: A case report and review of the literature. World J Emerg Surg 9:34.
- Rafols M, Bergholz D, Andreoni A, Knickerbocker C, Davies J, Grossman RA (2020) Bilateral Lumbar Hernias Following Spine Surgery: A Case Report and Laparoscopic Transabdominal Repair. Case Rep Surg 8859106
- Rona K, Bildzukewicz N (2002) Lumbar, Pelvic, and Uncommon Hernias. In: Shackelford's Surgery of the Alimentary Tract. pp 606–620.
- 11. Sundaramurthy S, Suresh HB, Anirudh A V., Prakash Rozario A (2016) Primary lumbar hernia: A rarely encountered hernia. Int J Surg Case Rep 20:53–56
- 12. Belekar DM, Dewoolkar V V., Desai AA, Butala UK (2014) Primary Grynfeltt's Hernia. Indian J Surg 76:145–147.
- 13. Loukas M, El-Zammar D, Shoja MM, Tubbs RS, Zhan L, Protyniak B, Krutoshinskaya Y (2008) The clinical anatomy of the triangle of Grynfeltt. Hernia 12:227–231.
- Loukas M, Tubbs RS, El-Sedfy A, Jester A, Polepalli S, Kinsela C, Wu S (2007) The clinical anatomy of the triangle of Petit. Hernia 11:441–444.
- Lillie GR, Deppert E (2010) Inferior lumbar triangle hernia as a rarely reported cause of low back pain: a report of 4 cases. J Chiropr Med 9:73–76
- Macchi V, Porzionato A, Morra A, Picardi E, Stecco C, Loukas M, Tubbs R, De Caro R (2017) The triangles of Grynfeltt and Petit and the lumbar tunnel: an anatomoradiologic study. Hernia 21:369–376.
- 17. Ahmed ST, Ranjan R, Saha SB, Singh B (2014) Lumbar hernia: A diagnostic dilemma. BMJ Case Rep bcr2013202085.
- Gupta L, Mala TA, Gupta R, Malla SA (2014) Lumbo-costovertebral syndrome with congenital lumbar hernia. APSP J Case Rep 5:5.

- Eshetu B, Mekonnen T, Berhane M (2019) Lumbo-Costo-Vertebral Syndrome with Congenital Lumbar Hernia: Case Report. Ethiop J Health Sci 29:413–416.
- Sinopidis X, Antoniou G, Alexopoulos V, Panagidis A, Georgiou G (2017) Lumbo-Costo-Vertebral Syndrome: An Iceberg with Tip of Hernia and Body of Spinal and Neurological Malformations. APSP J Case Rep 8:16.
- Suh Y, Gandhi J, Zaidi S, Smith NL, Tan MY, Khan SA (2017)
   Lumbar hernia: A commonly misevaluated condition of the bilateral costoiliac spaces. Transl Res Anat 8–9:1–5
- 22. Teoh B, Campbell N, Flanagan P, Campbell I (2019) Pathological lumbar hernia following recurrent retroperitoneal abscess. J Surg Surg Res 5:29–31.
- 23. Ka I, Gueye M, Thiam O, Akpo L, Toure A (2016) Strangulated lumber hernias in adults: A case report and review of the literature. Ann R Coll Surg Engl 98:e160–e161.
- Nguyen TTNH, Haque I ul, Rahman AA, Das A (2021)
   Traumatic lumbar hernia: successful mesh repair using bone anchors. ANZ J Surg 91:469–470.
- Huang Q, He H, Li Y, Zeng J (2020) A rare jejunum retroperitoneal hernia case report and literature review. BJR case reports 6:20200037.
- Nawabi A, Kahle AC, King CD, Nawabi P (2020) Small bowel obstruction due to retroperitoneal hernia following renal transplant: a case report. J Surg Case Reports rjaa467.
- Milosevic I, Dorion H, Ricchiuti D (2011) Incarcerated retroperitoneal hernia following total extraperitoneal laparoscopic radical nephrectomy. J Soc Laparoendosc Surg 15:424–426.
- Kamyab A, Hurley P, Jacobs MJ (2013) Retroperitoneal hernia following radical cystectomy: Case report. Hernia 17:137–139.
- Prabhu R, Kumar N, Shenoy R (2013) Iliac crest bone graft donor site hernia: Not so uncommon. BMJ Case Rep bcr2013010386.
- 30. Fadaee N, Zarrinkhoo E, Assani K, Capati I, Towfigh S (2021) Flank incisional hernia after lateral approach spine operations: presentation and outcomes after repair. Surg Endosc In press.

- 31. Vivas AC, Januszewski J, Hajirawala L, Paluzzi JM, Gandhi S V., Uribe JS (2019) Incisional hernia after minimally invasive lateral retroperitoneal surgery: Case series and review of the literature. Oper Neurosurg 16:368–373.
- 32. Galan T, Mohan V, Klineberg EO, Gupta MC, Roberto RF, Ellwitz JP (2012) Case report: incisional hernia as a complication of extreme lateral interbody fusion. Spine J 12:e1-6.
- 33. Wakabayashi M, Miyazaki Y, Aoki K, Yoshida H, Minoshima K, Kimura T, Domoto Y, Hosaka M, Funatsu K, Aisaki K, Hokari T (2021) Incisional hernia after extreme lateral interbody fusion on the lumbar spine: A case report. Int J Surg Case Rep 78:130–132.
- 34. Gundanna M, Shah K (2018) Delayed incisional hernia following minimally invasive trans-psoas lumbar spine surgery: Report of a rare complication and management. Int J Spine Surg 12:126–130.
- 35. Castle-Kirszbaum M, Goldschlager T (2019) Letter: Incisional Hernia after Minimally Invasive Lateral Retroperitoneal Surgery: Case Series and Review of the Literature. Oper Neurosurg 17:E188.
- 36. Barker PJ, Urquhart DM, Story IH, Fahrer M, Briggs CA (2007) The middle layer of lumbar fascia and attachments to lumbar transverse processes: Implications for segmental control and fracture. Eur Spine J 16:2232–2237.
- 37. Kanemura T, Satake K, Nakashima H, Segi N, Ouchida J, Yamaguchi H, Imagama S (2017) Understanding retroperitoneal anatomy for lateral approach spine surgery. Spine Surg Relat Res 1:107–120.
- 38. Tobin CE (1944) The renal fascia and its relation to the transversalis fascia. Anat Rec 89:295–311.
- Suwa H, Hatanaki J, Ohshita N, Gotoh K, Matsuoka N, Morizane A (2000) Postoperative Changes in Paraspinal Muscle Thickness After Various Lumbar Back Surgery Procedures. Neurol Med Chir (Tokyo) 40:151–155.



This work is licensed under Creative Commons Attribution 4.0 License

To Submit Your Article Click Here:

**Submit Manuscript** 

DOI: 10.31579/2690-1897/102

#### Ready to submit your research? Choose Auctores and benefit from:

- ► fast, convenient online submission
- > rigorous peer review by experienced research in your field
- > rapid publication on acceptance
- > authors retain copyrights
- > unique DOI for all articles
- > immediate, unrestricted online access

At Auctores, research is always in progress.

 $Learn\ more\ https://auctoresonline.org/journals/journal-of-surgical-case-reports-and-images$